

# PCI of LAD With Rare Unusual Takeoff

## A Case Presentation

*Sherif El-Biltagui*

Department of Cardiology  
University of Alexandria

## The Usual Anatomy Spider View

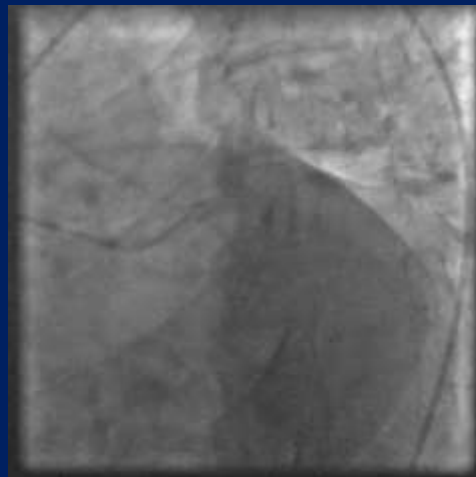

## The Usual Anatomy AP Cranial



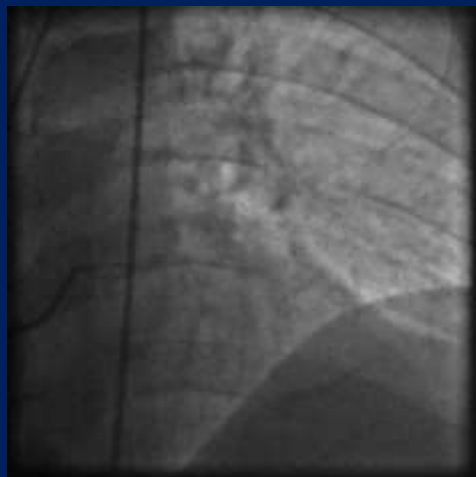

## Case I

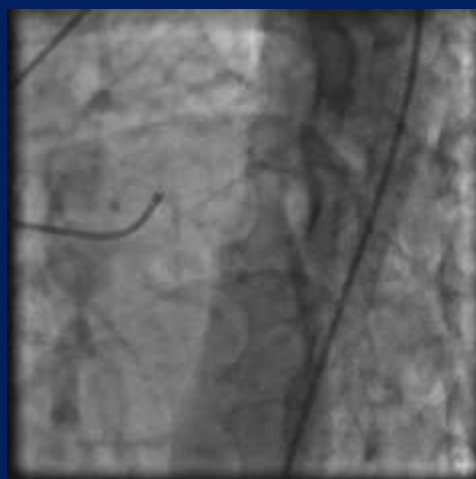

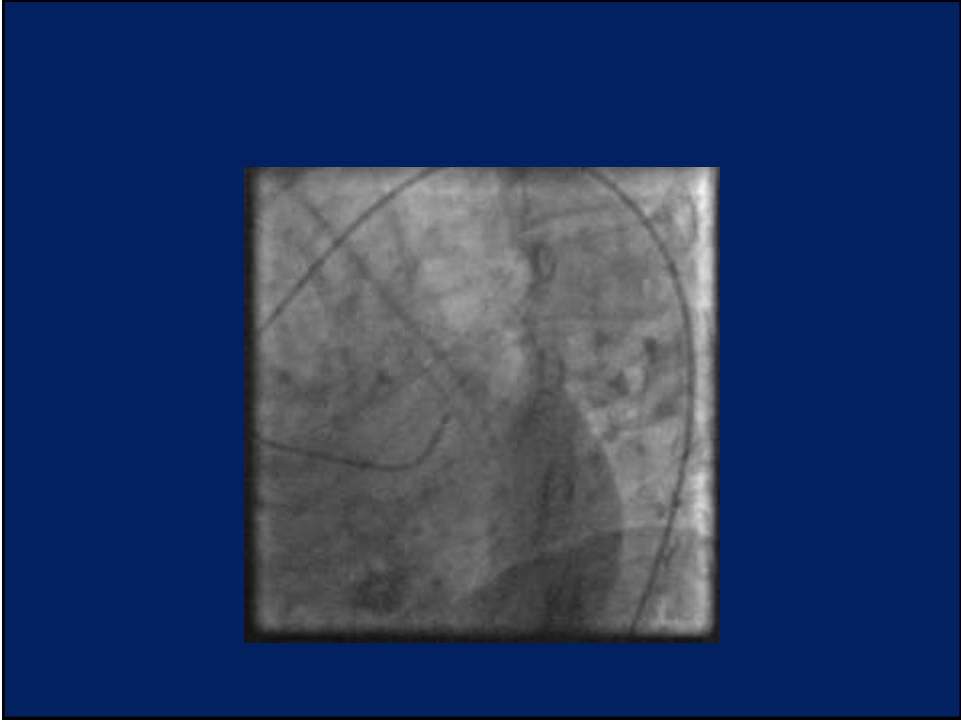

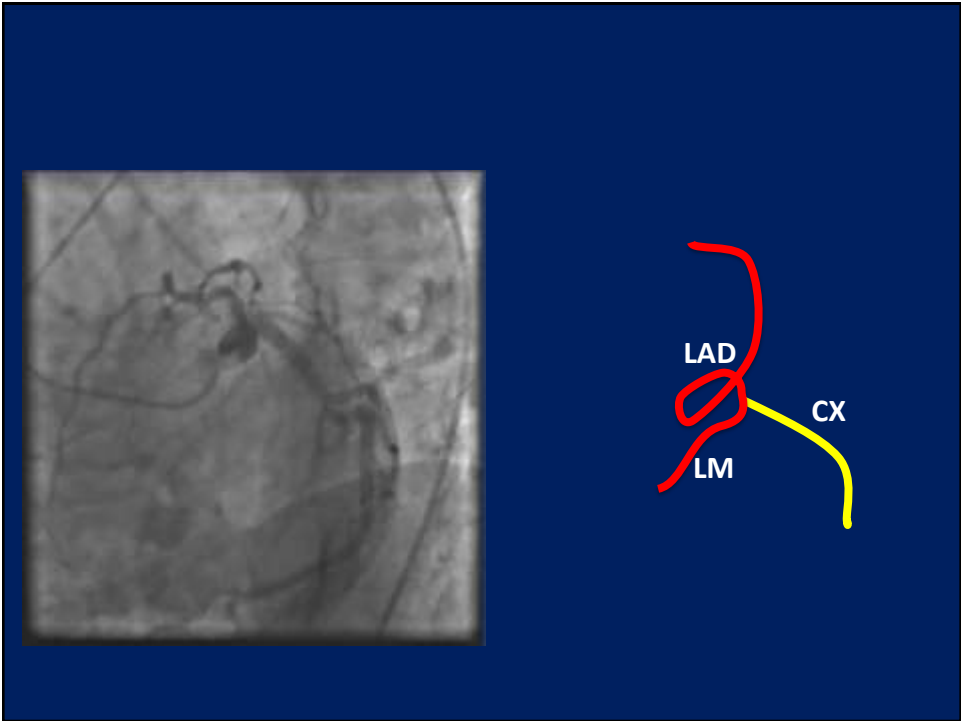

## The Diagnostic View



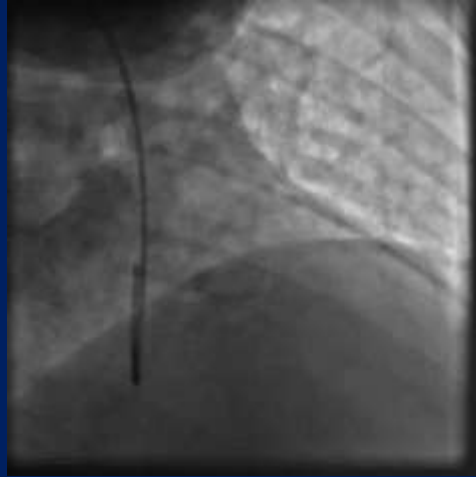

## Wasting Time...Wasting Wires

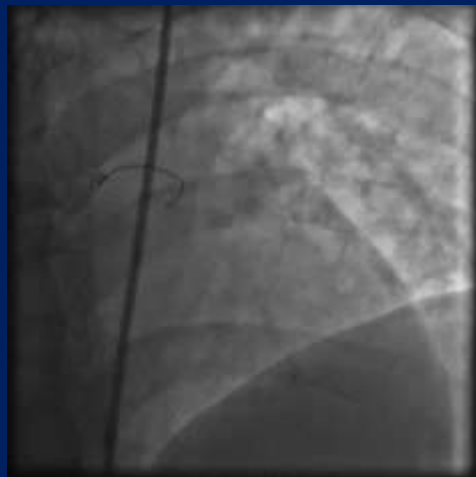

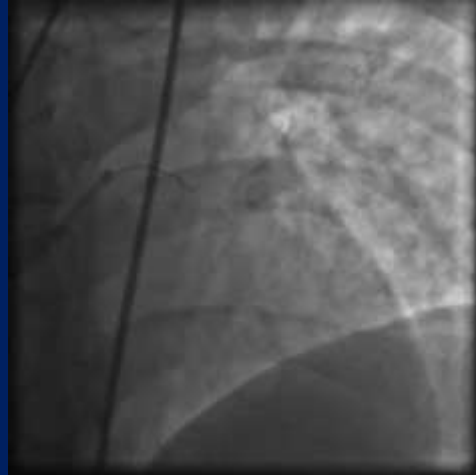

Unusual Takeoff = Unusual Curve

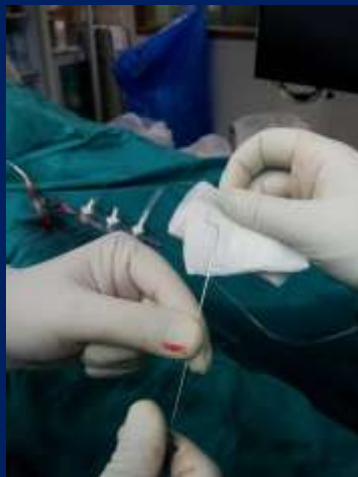

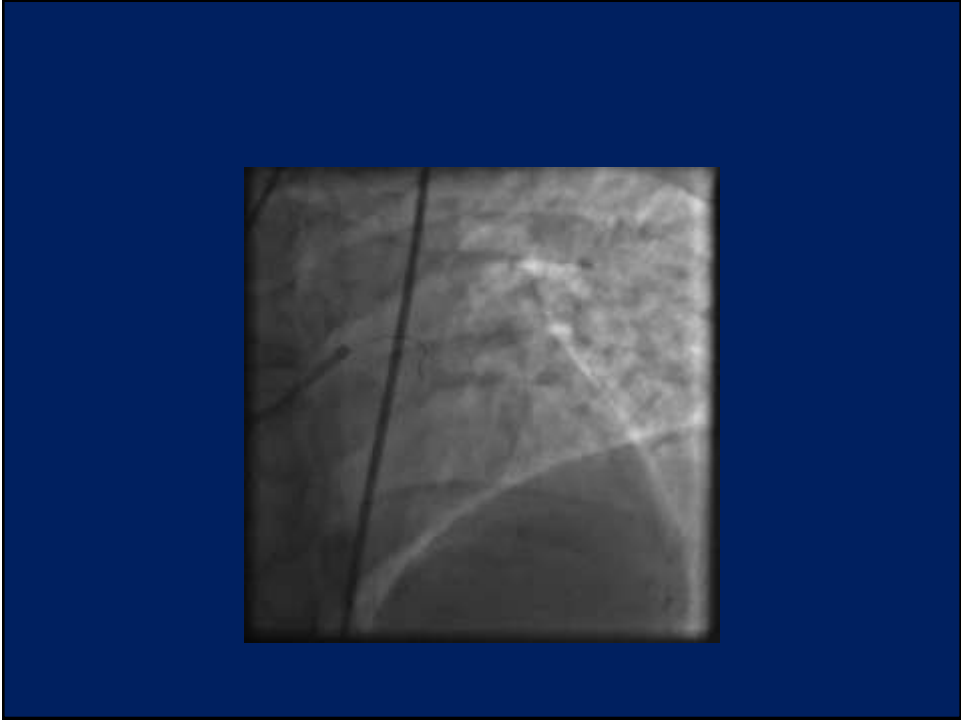

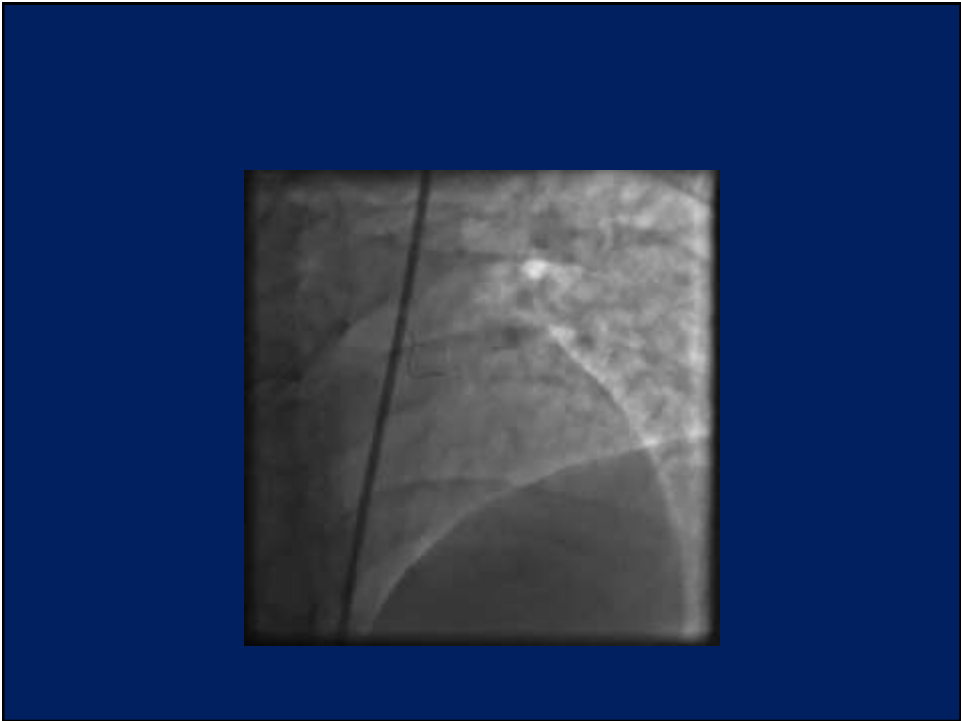

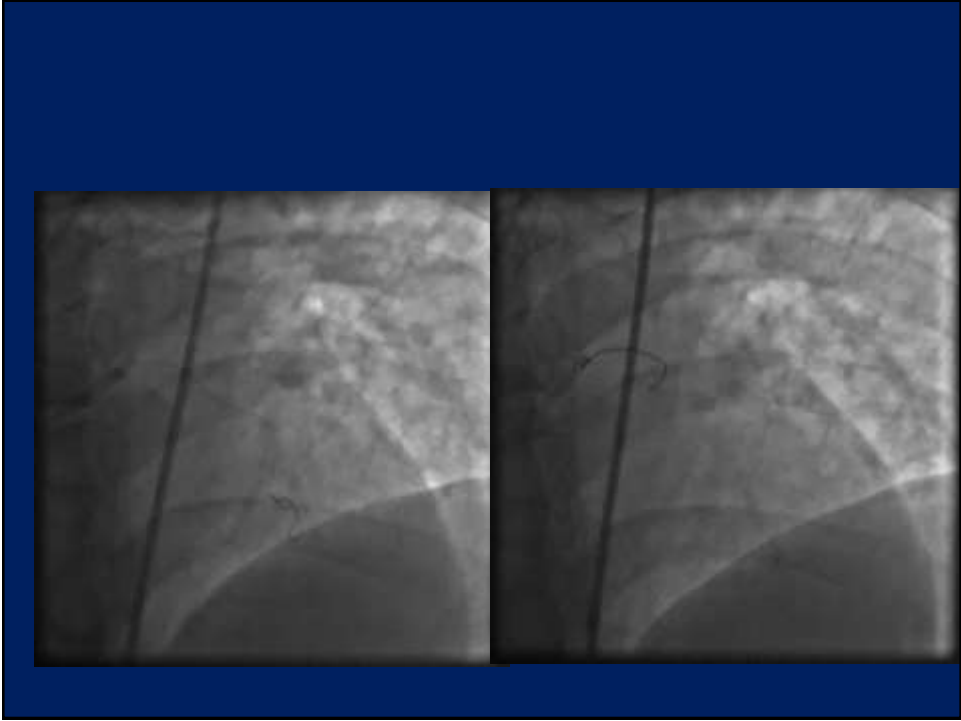

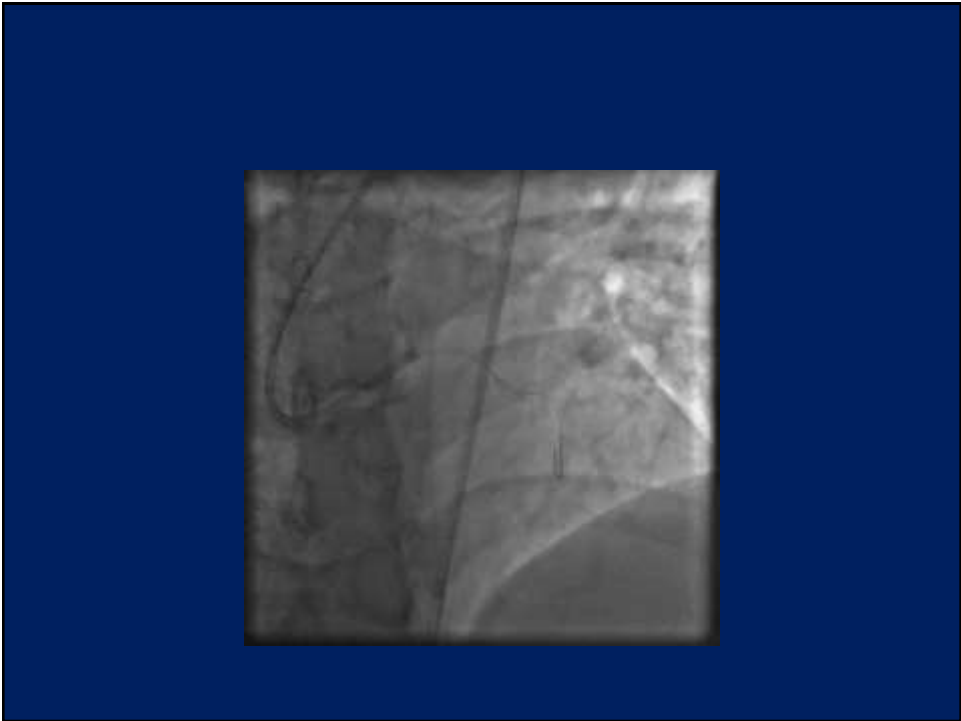

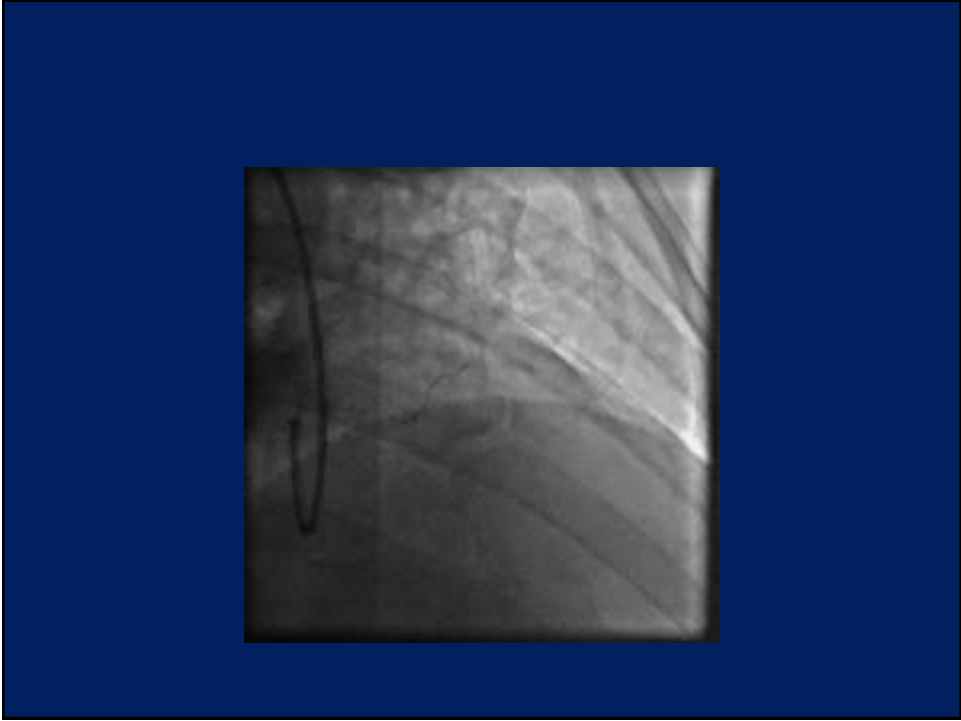

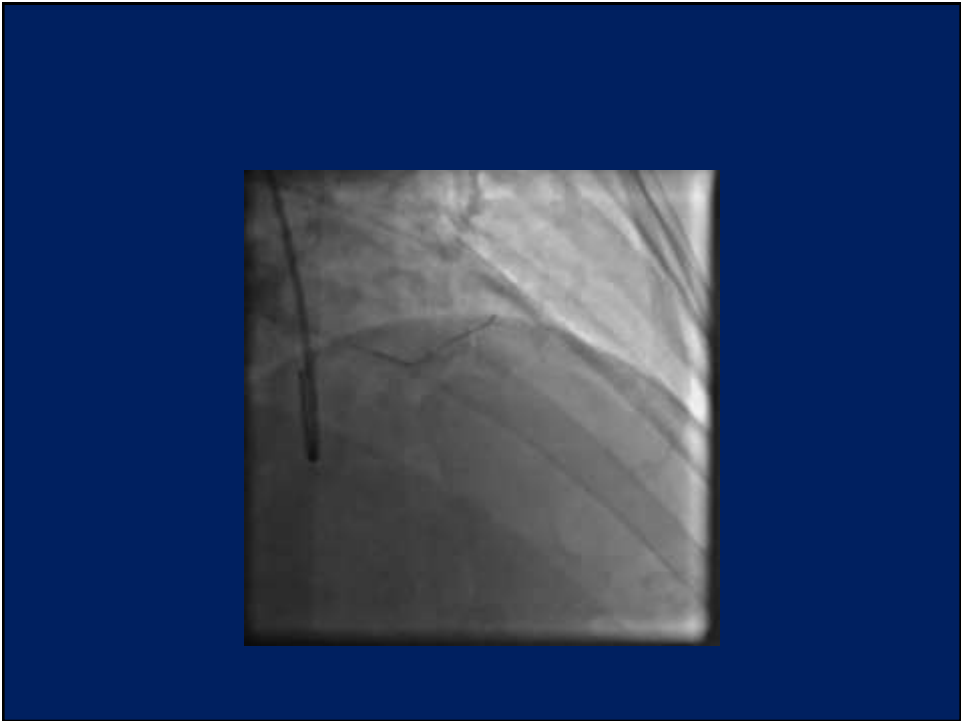

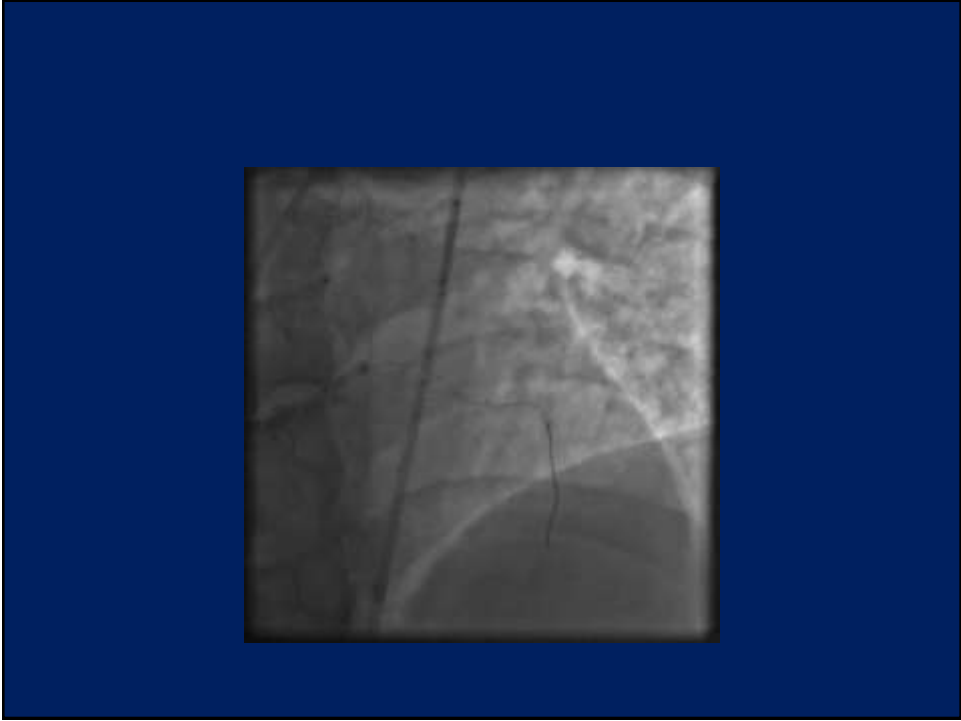

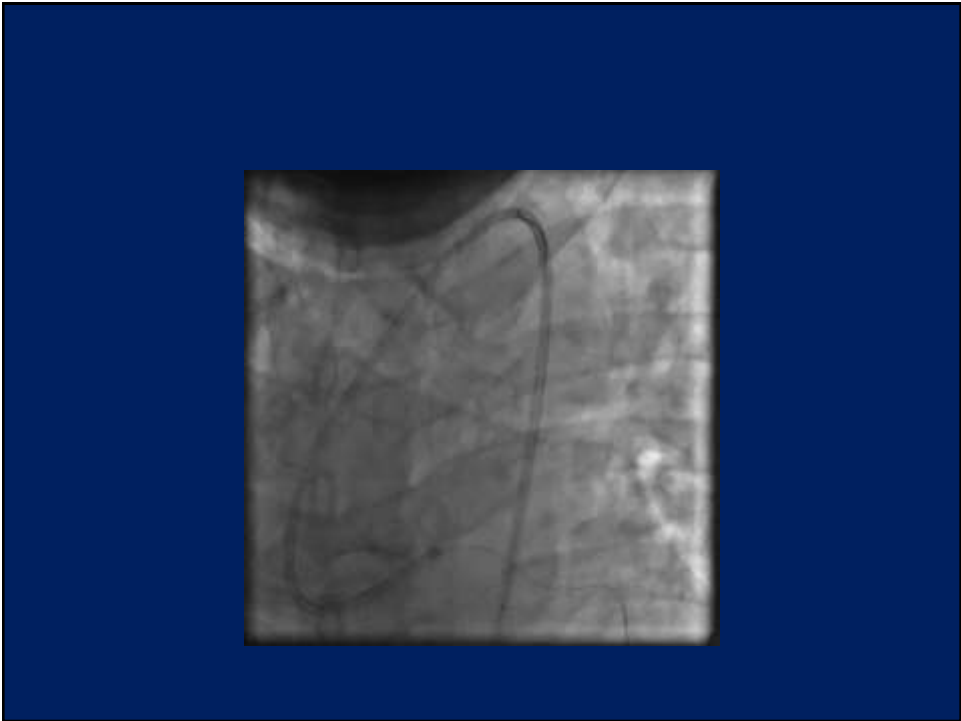

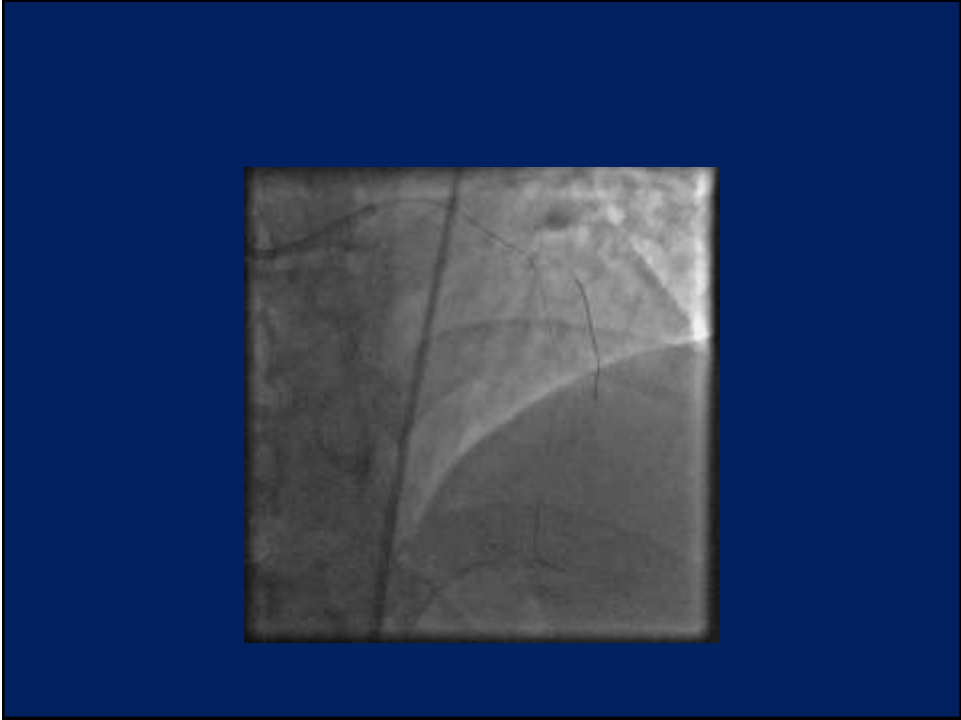

## Stenting LAD

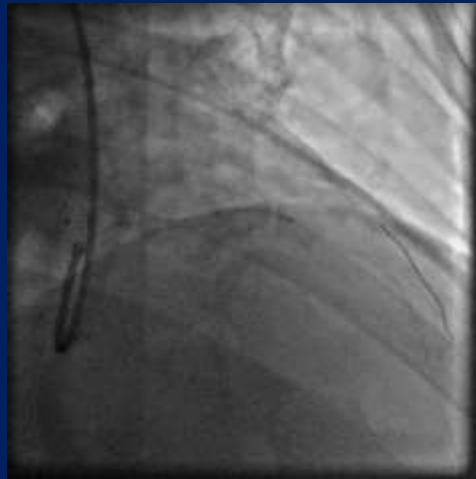

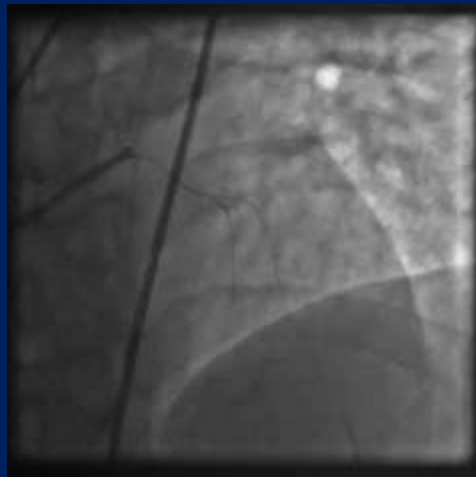

**POTT**



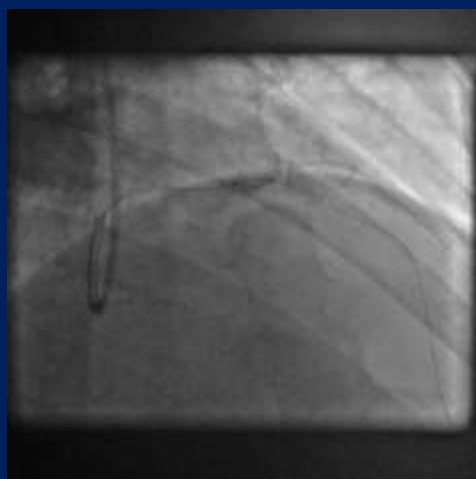

## POTT



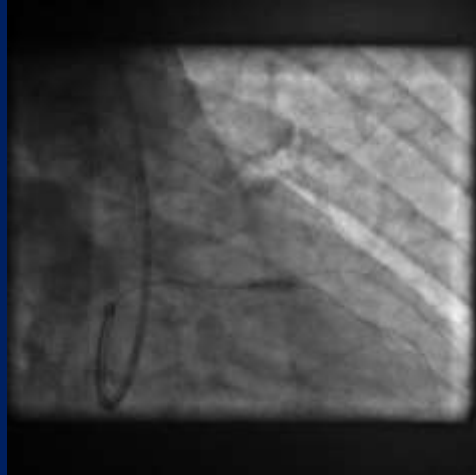

## Distal Recrossing



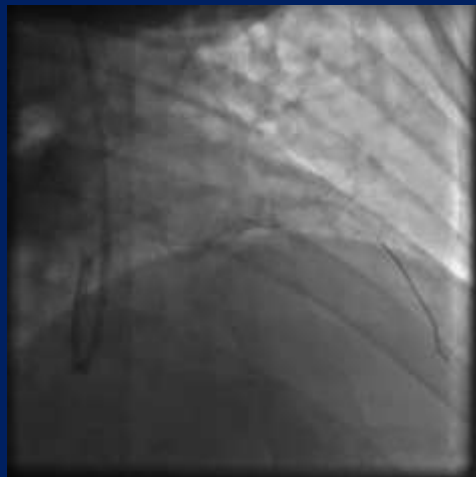

## Opening Struts



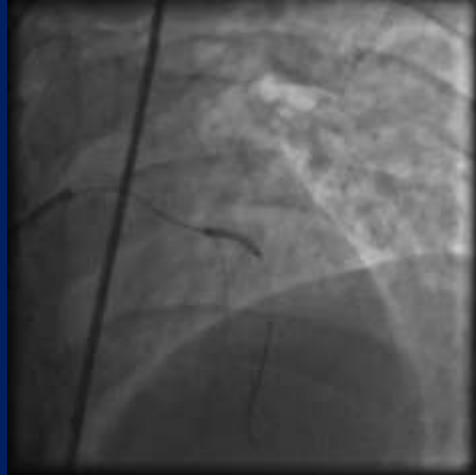

## Kissing

## Final Result



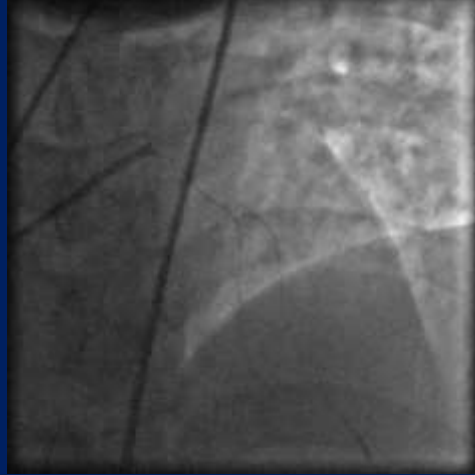

## Case II



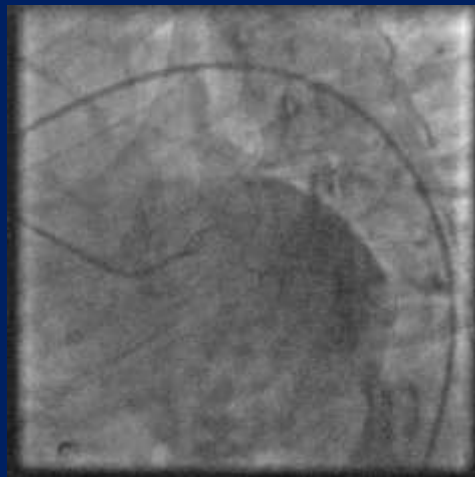

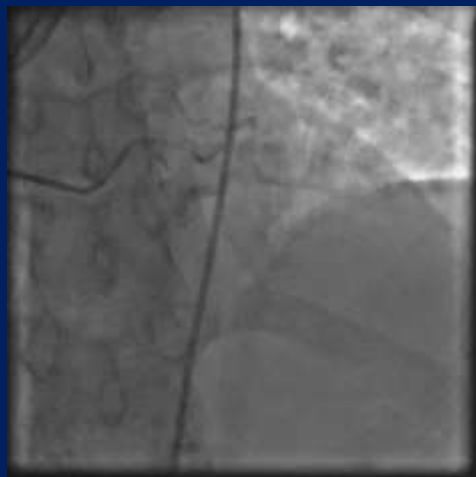

## Remembering the Curve



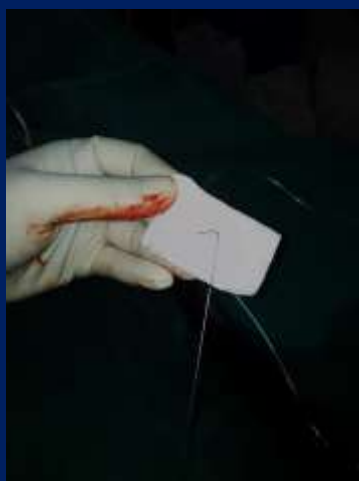

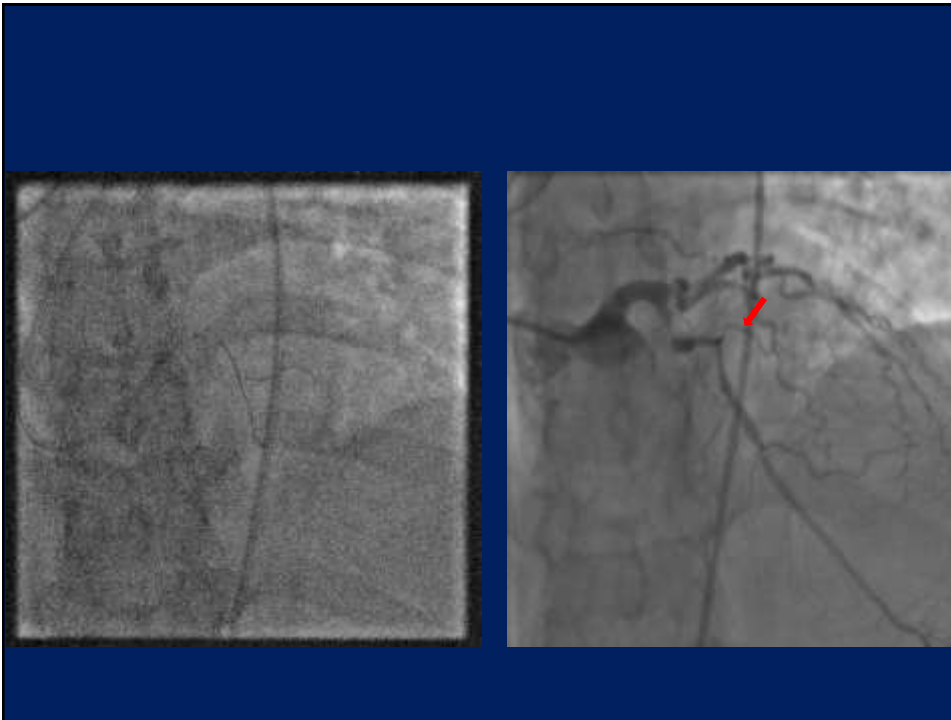

I love The Kinked Wire

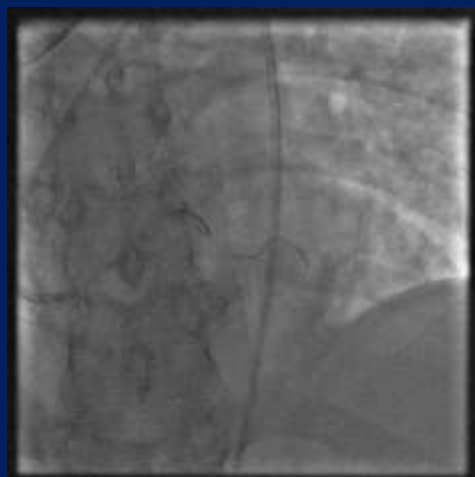

## Short Balloon On The First Wire

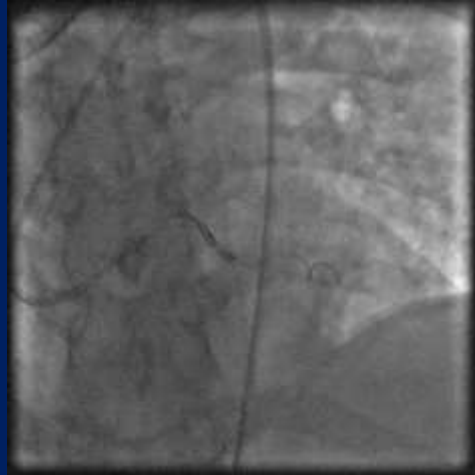

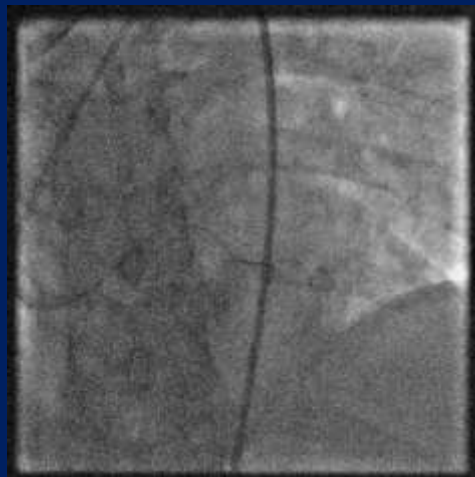

## Buddy Wire

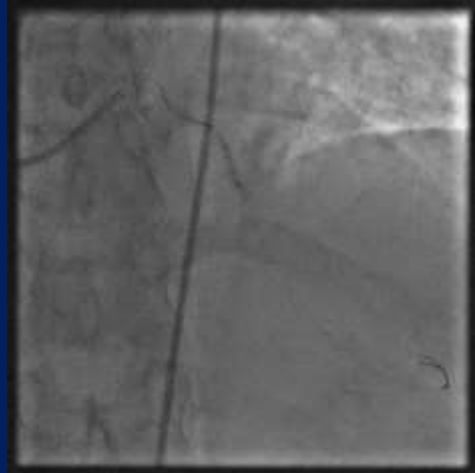

## More Predilatation Proximally

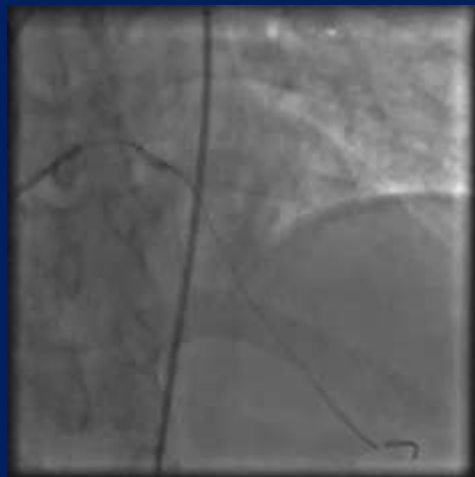

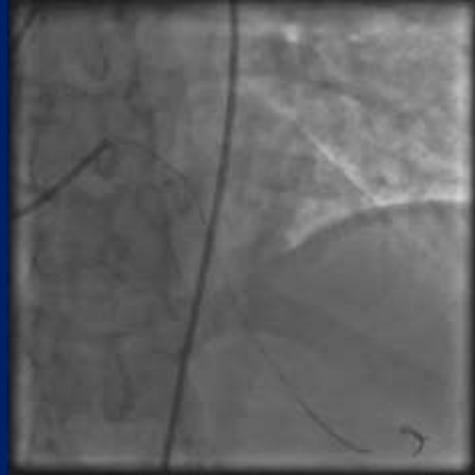

## Stenting Distally



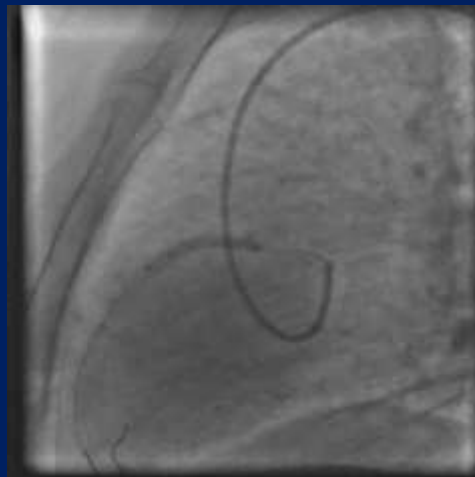

## Stenting Proximally



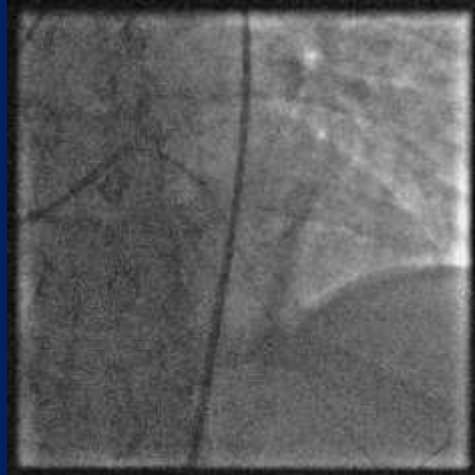

## Stenting Proximally



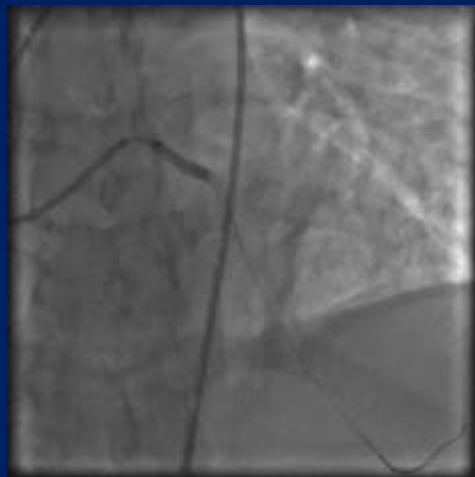

## Overlap



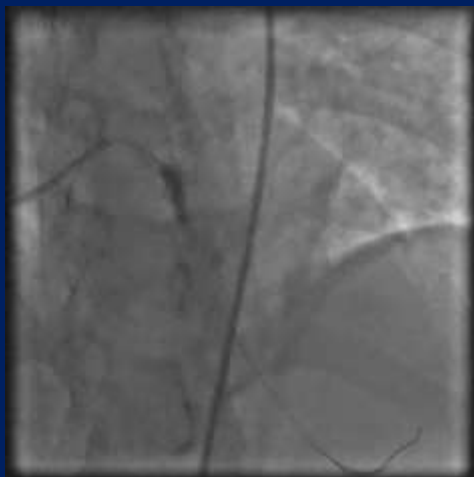

## NC Balloon



## NC Balloon



## Final Result

